The Human Liver

Front View



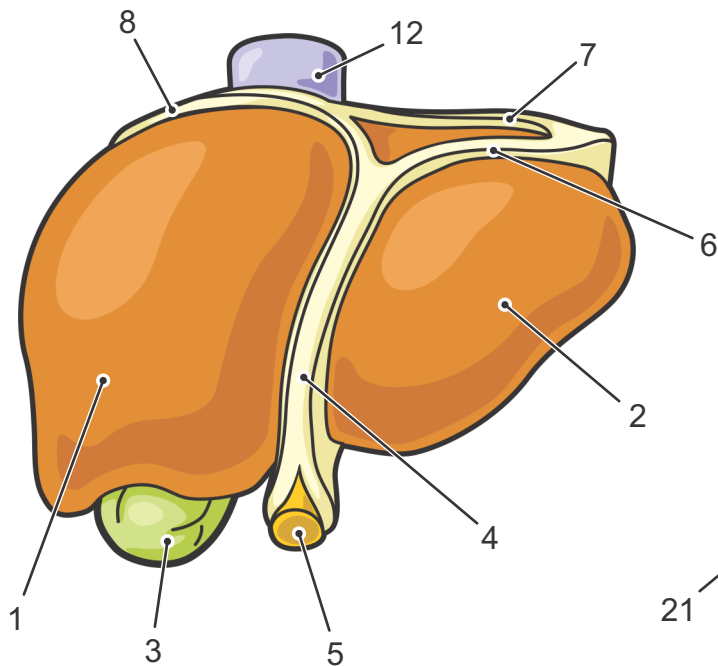

Back View



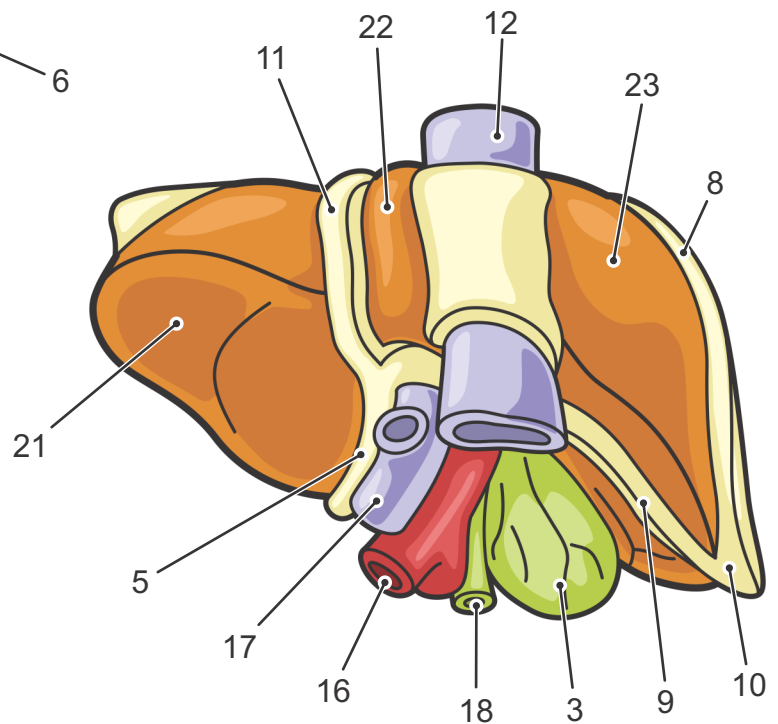

- 1·Right Lobe
- 2·Left Lobe
- 3·Gall Bladder
- 4·Falciform Ligament
- 5·Round Ligament (Ligamentum Teres)
- 6·Anterior layer of Left Triangular Ligament
- 7·Posterior layer of Left Triangular Ligament
- 8·Superior Layer of Coronary Ligament
- 9·Inferior Layer of Coronary Ligament
- 10·Right Triangular Ligament
- 11·Ligamentum Venosum
- 12·Inferior Vena Cava
- 13·Right Hepatic Vein
- 14·Middle Hepatic Vein
- 15·Left Hepatic Vein
- 16·Hepatic Artery
- 17·Portal Vein
- 18·Bile Duct
- 19·Glisson's Sheath (shown on back of lobe)
- 20·Branches of 16, 17, and 18 (shown with Glisson's Sheath cut-away)
- 21·Gastric Impression
- 22·Caudate Lobe
- 23·Bare Area



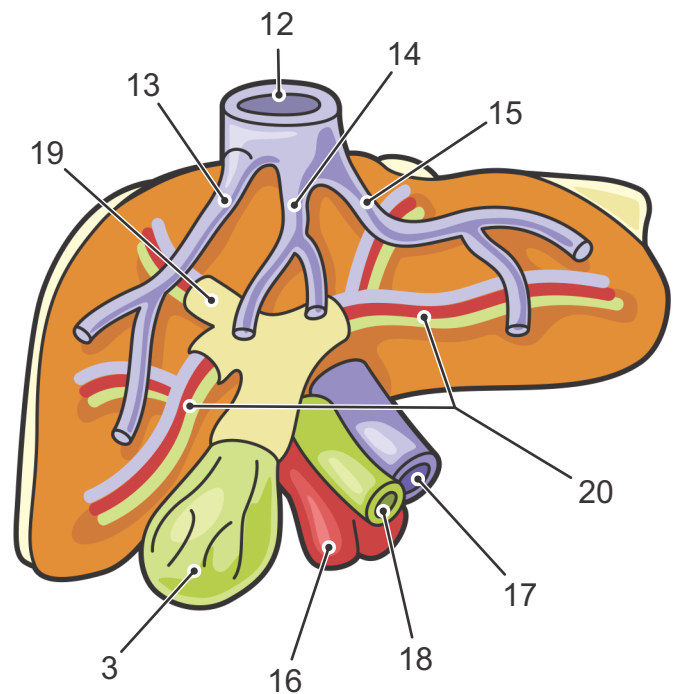

Front View (cutaway)